UNIVERSIDADE FEDERAL DO RIO GRANDE DO SUL FACULDADE DE ODONTOLOGIA

ISABELA CORRÊA DACOL

# IMPLANTES SUBPERIOSTEAIS PERSONALIZADOS (ISP) COM TECNOLOGIA DIGITAL: UMA REVISÃO DE LITERATURA

Porto Alegre 2024 ISABELA CORRÊA DACOL

## IMPLANTES SUBPERIOSTEAIS PERSONALIZADOS (ISP) COM TECNOLOGIA DIGITAL: UMA REVISÃO DE LITERATURA

Trabalho de Conclusão de Curso apresentado ao Curso de Odontologia da Universidade Federal do Rio Grande do Sul, como requisito parcial para obtenção do título de Cirurgião-Dentista.

Orientador: Prof. Dr. Tiago Fiorini

Porto Alegre 2024

Dados de catalogação-na-publicação:

CIP - Catalogação na Publicação

```
Dacol, Isabela Corrêa
Implantes Subperiosteais Personalizados (ISP) com
tecnologia digital: uma revisão de literatura /
Isabela Corrêa Dacol. -- 2024.
41 f.
Orientador: Tiago Fiorini.
Trabalho de conclusão de curso (Graduação) --
Universidade Federal do Rio Grande do Sul, Faculdade
de Odontologia, Curso de Odontologia, Porto Alegre,
BR-RS, 2024.
1. Implante Subperiostal Personalizado. 2.
Impressão em 3D. 3. Engenharia Biomédica. 4. Titânio.
5. Implantodontia. I. Fiorini, Tiago, orient. II.
Titulo.
```

Elaborada pelo Sistema de Geração Automática de Ficha Catalográfica da UFRGS com os dados fornecidos pelo(a) autor(a).

## ISABELA CORRÊA DACOL

## IMPLANTES SUBPERIOSTEAIS PERSONALIZADOS (ISP) COM TECNOLOGIA DIGITAL: UMA REVISÃO DE LITERATURA

Trabalho de Conclusão de Curso apresentado ao Curso de Odontologia da Universidade Federal do Rio Grande do Sul, como requisito parcial para obtenção do título de Cirurgião-Dentista.

Orientador: Prof. Dr. Tiago Fiorini

Porto Alegre, 13 de agosto de 2024.

#### AGRADECIMENTOS

A meus pais, Aline e Luciano, por me incentivarem a buscar meus sonhos e nunca medirem esforços para que eu pudesse realizá-los. Obrigada por me ensinarem, desde cedo, através do exemplo, a ter brio. À minha irmã, Manuela, por ser minha grande apoiadora e meu suporte. Aos meus avós, Dante, Itamar, Lana e Vânia, pela participação ativa na minha educação e por todo o amor, respeito e cuidado. À Júlia, por dividir a vida comigo e ser minha parceira para todas as horas. Amo vocês.

Ao meu orientador, Tiago Fiorini, que me acolheu no início do curso, com muitas inseguranças e me fez sentir parte da família Perio-Implanto UFRGS. Obrigada por acreditar na minha capacidade e pelas inúmeras oportunidades que mudaram a minha trajetória acadêmica. Ao Professor Juliano Cavagni, obrigada por ter aceitado fazer parte da minha banca examinadora e pela disponibilidade e gentileza de sempre.

Ao Professor Marcel Fasolo de Paris, por me apresentar, com generosidade, a especialidade mais linda da Odontologia. Sou profundamente grata pelas oportunidades. Tu és o responsável pela minha paixão pela Cirurgia e Traumatologia Buco-maxilo-facial. Saiba que tens meu eterno respeito e admiração.

Ao meu querido psicólogo, Thiago Loreto, que me guiou enquanto eu ainda não conseguia ver o caminho e me ensinou os trajetos para que eu pudesse trilhar sozinha e segura.

Aos meus incríveis amigos de turma, Amanda Calderan, Gabriela Bastos, Gabriela Sampaio, Guilherme Vidal, Luiza Costa, Roberto Carminatti e Sthéfani Barbosa, vocês foram um presente nessa reta final, comprovando que tudo acontece no tempo certo.

À Liga Acadêmica de CTBMF da UFRGS, que contribuiu para meu crescimento e proporcionou o contato com pessoas maravilhosas. Que nossos caminhos ainda se cruzem na profissão e na vida. Levarei vocês sempre no meu coração.

A todos os professores da Faculdade de Odontologia da UFRGS que contribuíram positivamente para a minha formação. Em especial, à Professora Adriana Corsetti, pelo exemplo de pessoa e profissional que és e à Professora Edela Puricelli, por ser fonte inesgotável de conhecimento e inspiração.

#### RESUMO

Introdução: A reabilitação dentária de pacientes com atrofias maxilares severas é desafiadora. Essa condição é comum em pacientes idosos, vítimas de traumatismos faciais, malformações congênitas ou após tratamento oncológico, exigindo cirurgias reconstrutivas complexas. Diversas terapêuticas têm sido propostas, incluindo enxertos ósseos, regeneração óssea guiada, elevação do seio maxilar, distração osteogênica e implantes zigomáticos. Contudo, tais tratamentos frequentemente implicam em múltiplas etapas cirúrgicas e alta morbidade, além de longos prazos até a entrega da prótese final. Os implantes subperiosteais personalizados (ISP) com tecnologia digital surgem como uma possível solução simplificada. Fixados sobre o osso maxilar/mandibular com parafusos corticais, possibilitam menos etapas cirúrgicas e reabilitação protética imediata. Ademais, através da tecnologia digital, são desenvolvidos de forma personalizada à anatomia do paciente, reduzindo riscos cirúrgicos e simplificando a técnica reabilitadora. **Objetivo:** Analisar a literatura relacionada aos ISP com tecnologia digital, identificando critérios de indicação, resultados clínicos e complicações associadas. Metodologia: Foi realizada uma busca eletrônica na base de dados MEDLINE (PUBMED) sem restrições de data. Resultados: Foram encontrados 14 artigos, abrangendo 305 pacientes/383 implantes subperiosteais de maxila/mandíbula. A taxa de sobrevivência foi de 93% após um acompanhamento médio de 22,9 meses. A complicação mais comum foi exposição da estrutura metálica do implante. Outras complicações incluem infecções e fratura da prótese. Conclusão: Os ISP com tecnologia digital são promissores no curto prazo. Aprimorar design e fixação são pontos críticos para reduzir complicações. Para entender melhor o impacto nos tecidos, é essencial realizar estudos prospectivos de longo prazo com amostras maiores.

**Palavras-chave**: Implante Subperiostal Personalizado; Impressão em 3D; Engenharia Biomédica; Titânio

#### ABSTRACT

Introduction: Dental rehabilitation of patients with severe maxillary atrophy is challenging. This condition is common in elderly patients, those with facial trauma, congenital malformations, or following oncological treatment, requiring complex reconstructive surgeries. Various therapies have been proposed, including bone grafts, guided bone regeneration, maxillary sinus elevation, osteogenic distraction, and zygomatic implants. However, these treatments often involve multiple surgical stages and high morbidity, as well as long delays before the final prosthesis is delivered. Customized subperiosteal implants (CSI) with digital technology present a potential simplified solution. Fixed onto the maxillary/mandibular bone with cortical screws, they allow fewer surgical stages and immediate prosthetic rehabilitation. Furthermore, through digital technology, they are customized to the patient's anatomy, reducing surgical risks and simplifying the rehabilitative technique. **Objective**: To review the literature on CSI with digital technology, identifying indications, clinical outcomes, and associated complications. Methodology: An electronic search was conducted in the MEDLINE (PUBMED) database with no date restrictions. Results: Fourteen articles were found, covering 305 patients/383 subperiosteal implants in the maxilla/mandible. The survival rate was 93% after a mean follow-up of 22.9 months. The most common complication was exposure of the implant's metal structure, with other complications including infections and prosthesis fractures. Conclusion: CSI with digital technology show promise in the short term. Improving design and fixation are critical to reducing complications. To better understand the impact on tissues, long-term prospective studies with larger sample sizes are essential.

Keywords: Customized Subperiosteal Implant; 3D Printing; Biomedical Engineering; Titanium

## SUMÁRIO

1	INTRODUÇÃO	7
2	ARTIGO CIENTÍFICO	10
3	CONCLUSÃO	
	REFERÊNCIAS	

## 1 INTRODUÇÃO

O tratamento reabilitador com implantes dentários é amplamente adotado e buscado para pacientes edêntulos parciais e totais, com taxas de sucesso significativas a médio e longo prazo (Esposito; Ardebili; Worthington, 2014). Contudo, a quantidade e a qualidade do osso disponível são características fundamentais para a viabilidade da instalação de implantes osseointegráveis (Rocchietta; Fontana; Simion, 2008). A reabilitação odontológica de pacientes com áreas desdentadas e atróficas na maxila e mandíbula representa um desafio considerável para os profissionais da odontologia. Essas condições são comumente observadas em pacientes idosos com comprometimento de saúde, indivíduos pós-traumáticos e pacientes oncológicos, demandando procedimentos cirúrgicos reconstrutivos (Rocchietta; Fontana; Simion, 2008). Diversas abordagens são empregadas, incluindo enxertos ósseos, regeneração óssea guiada com o uso de membranas absorvíveis ou não, osteotomias mandibulares, levantamento do seio maxilar (Mangano et al., 2015), distração osteogênica (Baas et al., 2015), implantes zigomáticos (Brånemark et al., 2004), protocolos All-on-4 (Maló; Rangert; Nobre, 2005) e fraturas de crista óssea (ridge split) (Anitua; Begoña; Orive, 2013). Tais procedimentos podem ser realizados isoladamente ou em combinação antes da colocação de implantes convencionais endoósseos, com o intuito de aumentar a estrutura óssea (Rocchietta; Fontana; Simion, 2008). Apesar da variedade dos tratamentos para casos de atrofia óssea, esses muitas vezes resultam em uma solução protética limitada, não influenciando positivamente na função mastigatória e a qualidade de vida desses pacientes (Dimitroulis et al., 2023). As principais desvantagens desses tratamentos são as várias etapas cirúrgicas, cirurgias complexas e demoradas, com alta morbidade e prazos prolongados entre o início do tratamento e a entrega da prótese final (Aghaloo; Moy, 2007).

Pacientes com atrofia maxilar ou perda significativa de altura e espessura óssea na mandíbula podem se beneficiar de abordagens de tratamento simplificadas, como o uso de implantes subperiosteais personalizados (ISP) (Dimitroulis *et al.*, 2023). O ISP é um tipo de implante que é colocado sob o periósteo, diretamente sobre o osso maxilar ou mandibular (Linkow; Ghalili, 1998, 1999) e possui componentes transmucosos que servem de conexão entre o implante e a prótese fixa (Linkow, 2000; Linkow; Ghalili, 1999). As principais vantagens desse tipo de implante quando comparado com outros tratamentos é a sua rápida recuperação e os baixos riscos quando comparado a outras alternativas usadas em situações de atrofia maxilar ou mandibular, como o implante zigomático, que pode resultar em sinusite, parestesia e penetração da cavidade orbital ou região peri-ocular (Chrcanovic; Abreu, 2013). Devido ao desenvolvimento de um dispositivo implantável personalizado construído especialmente sobre a condição óssea disponível, a técnica se torna simplificada e possibilita a reabilitação imediata em casos com áreas extremamente atróficas (Bodine; Yanase; Bodine, 1996).

O uso de implantes subperiosteais foi descrito pela primeira vez por Dahl em 1943, mas ganhou relevância após a publicação de Goldberg & Gerskoff no final da década de 1940 (Linkow; Iyer; Piermatti, 2023). Entretanto, a instalação dos implantes subperiosteais foi abandonada devido a processos rudimentares de fabricação e alto custo, assim como complicações frequentes observadas no longo prazo (Nemtoi *et al.*, 2022). Na década de 1960, com a descoberta da osseointegração, a implantodontia evoluiu de um tratamento experimental para os implantes endoósseos que são utilizados até os dias de hoje. Porém, mesmo os implantes endoósseos não são indicados para todos os tipos de pacientes e apresentam algumas limitações (A El-Sawy; A Hegazy, 2024).

Atualmente, com o avanço tecnológico e ampliação dos recursos digitais (tomografias, aparelhos de escaneamento intra oral, softwares de desenhos, impressão 3D, CAD/CAM), associados a técnicas de fabricação que resultaram em diminuição do seu custo de confecção e maior precisão, fizeram com que esse tipo de implante, agora de forma personalizada, voltasse a ser avaliada com bastante interesse (Colombo et al., 2017; Dumitrescu et al., 2021; Martu et al., 2022; Sonmez et al., 2018; Van Noort, 2012). Dentre as técnicas de manufaturação aditivas, destaca-se a sinterização direta a laser de metal (DMLS), que é uma técnica de fabricação aditiva que utiliza um laser de alta potência para fundir metais em forma de pó, construindo um modelo 3D estratificado, camada por camada, através de um arquivo CAD dividido em camadas finas. Esse processo cria uma série de imagens bidimensionais que, sobrepostas, formam a tridimensionalidade do produto (Mangano et al., 2014) e possibilitam a fabricação de próteses maxilo-faciais feitas sob medida e até implantes perfeitamente adaptados à anatomia específica do paciente com sucesso clínico de 85% em 4 anos (Dimitroulis et al., 2023). Apesar de serem inovadores e promissores, os implantes subperiosteais personalizados são dispositivos relativamente novos e ainda existe certa limitação de publicações científicas relacionadas ao tema (Herce-López et al., 2024). Portanto, faz-se necessário o aprofundamento no tema e a construção de conhecimento que possam contribuir para as novas alternativas de processo de confecção e diminuição de custos

desses dispositivos, para oferecer um tratamento mais simplificado, rápido e com menor morbidade para os pacientes com reabsorção óssea severa de maxila e mandíbula.

Nessa perspectiva, esta revisão de literatura narrativa se propôs a investigar os trabalhos publicados até o presente momento relacionados ao uso de implantes subperiosteais personalizados (ISP) com tecnologia digital.

## 2 ARTIGO CIENTÍFICO

Customized Subperiosteal Implants (CSI) with Digital Technology: A Literature Review Isabela Corrêa Dacol, Tiago Fiorini

### Abstract

**Purpose** The aim of the present study was to perform a literature review on customized subperiosteal implants (CSI) to assess implant survival and complications rate of modern subperiosteal implants (CAD designed and additively manufactured).

**Methods** A manual electronic search was conducted in the MEDLINE (PUBMED) database, without date restrictions.

**Results** A total of 14 articles included in the review (6 cohort studies and 8 case series) involved a total of 305 patients (165 female / 140 male; weighted mean age 59.9 years) and 383 unilateral/bilateral, maxillary/mandibular implants. After a weighted mean follow-up time of 22.9 months, the survival rate was 93%. Twenty failures reported (5.2%), 66 implants (17.2%) presented partial exposure, 27 patients (8.8%) suffered soft tissue or persistent infection. Fracture of the interim prosthesis was reported in 10 of the 305 patients (3.2%) in which the use of a provisional prosthesis was reported.

**Conclusions** Within the limitations of this study, digital customized subperiosteal implants demonstrated favorable short-term survival rates. However, a significant number of complications related to soft tissue were observed. Additional research is required to evaluate their clinical performance over the medium and long term.

Keywords Customized Subperiosteal Implant; 3D Printing; Biomedical Engineering; Titanium

#### Introduction

Initially described by Dahl in 1943, subperiosteal dental implants emerged in Sweden and the United States [1] as an alternative for edentulous patients who had poor results with conventional rehabilitations. These implants were custom-made fixtures placed beneath the periosteum, stabilized by contact with the underlying bone through fixation screws and the fibro-mucous tissue that covered them [2–5]. Typically fabricated from cobaltchrome or titanium alloys, they were prosthetized with transmucosal abutments emerging within the oral cavity [2-4]. The technical process of manufacturing subperiosteal implants was intricate and involved capturing a detailed impression of the residual bone, which required a preliminary surgical session that often caused considerable discomfort to patients [6]. During the subsequent surgical implantation, the accuracy of these implants was notably imprecise, leading to unpredictable clinical outcomes [5-7]. Moreover, the necessity to modify these implants during the procedure could extend surgery times, increasing the risk of infections and other complications [6,7]. They were utilized for many years, but due to challenges in their placement [5] and elevated rates of complications [6,7], were eventually supplanted by endosseous root-form dental implants in the 1960s with the advent of the concept of osseointegration by Brånemark, which marked a pivotal shift from experimental treatments to highly predictable solutions for tooth replacement [2].

Adequate bone quantity and quality is essencial for endosseous implant insertion. If there is insufficient bone, there are currently three available options. The first involves using reconstructive materials and techniques such as bone grafting [8], guided bone regeneration [9], alveolar ridge splitting [10], distraction osteogenesis [11], or sinus augmentation [12]. The second approach for placing endosseous implants in challenging anatomical sites, without relying on bone regeneration, involves the use of short [13], narrow [14], or tilted implants [15]. Additionally, zygomatic [16] and pterygomaxillary implants [17] are available, though they are less commonly used in routine practice. The challenge with these methods lies in their extended treatment duration and the potential for intraoperative and postoperative complications, stemming from the complexity of the procedures. Furthermore, these approaches can result in increased costs for the patient [18].

Advancements in digital technology has marked a transformative era in dentistry [19] and have led to a reevaluation of earlier concepts, such as subperiosteal implants [20,21]. These advances, including cone beam computed tomography (CBCT) (that significantly minimized the radiation exposure to patients) [22], intraoral scanners [23], digital software, 3D printers, and other innovative tools [24] have streamlined, enhanced, and accelerated numerous procedures, mading it feasible to fabricate patient-specific implants [25]. Customized subperiosteal implants with digital technology may present some advantages in treating patients with bone atrophy, such as a single surgical session, the possibility of ambulatory realization, reduction of surgical time, lower costs for the patient, precision that increases predictability and safety in the short term have renewed clinicians' interest in subperiosteal implants. This review aims to evaluate the clinical performance of digital customized subperiosteal implants by examining the available literature on their survival rates and complication frequencies.

#### Materials and methods

An electronic search was performed on MEDLINE via PubMed. The search was restricted to English-language reports on subperiosteal implants created using digital technology. Furthermore, manual searches were carried out within the reference lists of the selected articles.

The PubMed database was searched with the following keywords: "Dental Implantation, Subperiosteal" [MeSH Terms] OR "Subperiosteal Implant" [All Fields] OR "Subperiosteal Implants" [All Fields] OR "Juxta-osseous Implants" [All Fields] and manual searches within the same databases using additional free-text terms such as "Custom-made Implants," "Direct Metal Laser Sintering," "Patient-specific Implants," and "Additively Manufactured Implants" without date restrictions.

Two reviewers independently assessed the relevant publications (ICD and TF). They reviewed the titles and abstracts, and thoroughly read the full text of any articles considered pertinent. The inclusion criteria were as follows: the study population had to involve individuals treated with subperiosteal implants made using digital technology, specifically in severely atrophied jaws among both completely and partially edentulous groups, as well as patients with congenital and acquired defects resulting from tumor resections in the maxilla and mandible. The outcomes evaluated included the implant survival rate, any kind of complications such as implant mobility, dehiscence, or framework exposure and prosthetic issues such as fractures of temporary or permanent

dentures. Articles involving the same patient series that is already part of another research project [26], complex reconstructive surgery [27], articles involving traditional subperiosteal implants [28] were excluded. The search included articles published up to May 2024.

## Results

The initial search provided 414 articles. Additional searches identified 7 more articles. Before screening, 373 articles were removed. Additionally, 31 articles were removed after the abstract review. 17 articles were selected for full-text analysis, but after a deep analysis of the articles, 3 were excluded.

- Not meeting the inclusion criteria [28].
- Same patient series as in another already included study [26].
- Complex reconstructive surgery, such as microvascular bone reconstruction [27].

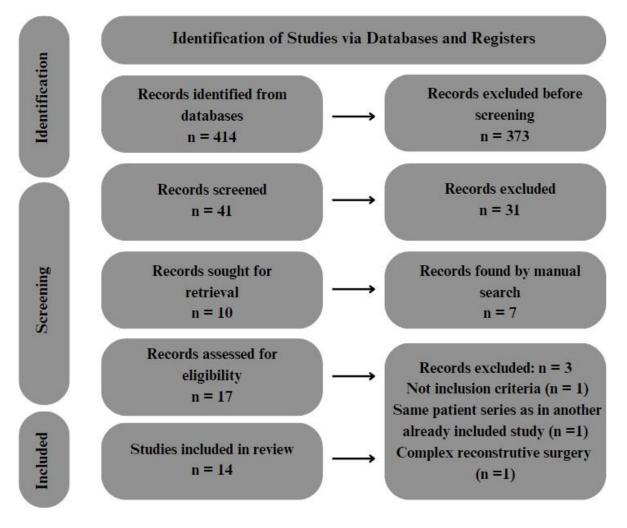

Fig 1 Summarizes the study selection process.

#### **Study characteristics**

The 14 articles included in the review corresponded to 6 cohort studies (1 prospective, 3 retrospective multicentric, 1 retrospective and 1 observational clinical study) and 8 case series, that involved a total of 305 patients and 383 unilateral/bilateral, maxillary/mandibular implants. No RCTs were found during the literature search. All the included articles had been published from 2017 onwards.

#### Synthesis of results

#### **Sample Characteristics**

The selected articles included data from 383 implants placed in 305 patients (165 female / 140 male) with a mean age of 59.9 years-old. The location of the implants was specified for 313 implants (252 maxilla/61 mandible) and not reported for 70.

The main reason for implantation was bone atrophy. A Cawood-Howell atrophy type V or higher was the inclusion criteria in 6/14 studies, responsible for 191 out of 383 implants (50%). In 5 patients (1,6%) a resective/maxillectomy had been previously performed. In another study, the presence of cleft lip and palate deformity (CLP) were the cause of bone atrophy (6 patients) and oral malignancy treatment or agressive oral lesion treatment was the reason in another 19 patients. Details on sample description are available on Table1.

#### **Device Characteristics**

All the implants were manufactured in titanium alloys (Table 2). Ti Grade V was used in 4 studies, Ti Grade 23 in 5, while one study used Ti64 1/14 and one Ti Grade IV. The type of alloys was not reported in another 3 studies. In the study of Mounir et al.[29], 5 implants included in one group were manufactured in polyether-ether-ketone (PEEK). Data from these 5 PEEK implants not included in our manuscript.

The manufacturing technique in all studies were additive 3D printing, Direct Metal Laser Sintering (DMLS) in 4/14, Selective Laser Melting (SLM) in 5/14, Sinterization 2/14, Electron Beam Melting (EBM) 1/14 and in 2/14 technique was not specified in the text. Different implant designs were used, but in all cases a variable number of osteosynthesis screws were employed to anchor the framework to the bone, with diameters ranging from  $\emptyset$ 1.5-2.3mm. The surface in contact with the bone was porous (rough) in 5 studies (66 implants), polished (electroerosion) in 2 studies (100 implants) and not stated in 7 studies (217 implants).

#### **Prosthetic Characteristics**

In the prosthetic rehabilitation, 252 (66%) required a full-arch rehabilitation, 41 (10%) a partial restoration and in 90 patients (22,5%) the type of rehabilitation was not specified. Two hundred and seventy-three implants (71%) supported a fixed denture and six implants (1,5%) supported a removable denture, while in 104 (26,06%) implants it was not reported (Table 3).

In 11 out of 14 studies, provisional prostheses were used, while in 3 studies, this information was not reported, varying from immediate installation to 2 weeks postsurgery. The prosthetic connection was screw-retained in 7 out of 14 cases (50%), cemented in 4 out of 14 cases (28,5%), and not reported in 3 out of 14 cases (21,5%). In most of the studies, the prosthesis impression technique was not specified (8 out of 14 studies). Definitive prostheses were highly variable in terms of manufacturing techniques, materials, and time of loading.

#### **Clinical Procedures**

Surgical procedures were conducted under local anesthesia in 50% of the studies (243 implants), while general anesthesia was utilized in 3 studies (40 implants). The anesthesia type was not specified in 3 out of 14 studies (100 implants).

Of the 14 studies reviewed, 7 utilized postoperative antibiotics, specifically amoxicillin combined with clavulanic acid, with varying dosages and durations. Four studies employed anti-inflammatory medications, and five studies included postoperative rinses with 0.12% chlorhexidine gluconate. One study reported the use of either 10 million units of penicillin or 600 mg of clindamycin administered intravenously during surgery, while another study mentioned the application of ice as part of postoperative care. Data on medication use and postoperative instructions were not provided in 6 of the studies.

The surgical time was reported in 50% of studies and the mean time was 103.1 minutes.

AUTHORS YEAR COUNTRY	TYPE OF STUDY	N (PATIENTS)	MEAN AGE (YEARS)	SEX	N (IMPLANTS)	CAUSE OF BONE DEFECT	INCLUSION CRITERIA
Cerea et al., 2018, Italy[30]	Retrospective Multicenter	70	62.8 (range 62 to 79)	31F/39 M	70	Bone atrophy	Age > 60 years Nonsmoker and not bruxist Treated with DMLS manufactured subperiosteal implant - 2-year minimum follow-up
Cebrián et al., 2022, Spain [31]	Case series	4	66.2 (range 59 to 72)	1F/3M	20	Maxillectomy	Maxillary oncological defect that had been reconstructed with a subperiosteal implant
Dimitroulis et al., 2023, Australia [32]	Case series	21	59.1 (range 31 to 80)	14F/7M	21	Bone atrophy Maxillectomy (1/21)	Nonsmoker Partial or fully edentulous arches Not suffering from a terminal ill or severe medical condition (as radiotherapy of the jaws) Cawood–Howell atrophy (CHA) $\geq$ 5
Mangano et al., 2020, Russia [33]	Case series	10	69.6 (range 68 to 75)	6F/4M	10	Bone atrophy	Age > 65 years Nonsmoker - Healthy patients Partially edentulous (≥ 2 teeth) Residual bone < 10 mm Regenerative bone surgery unwillingness

**Table 1**. Summary of included studies: study design, demographic data and defect description of the included sample

Nemtoi et al., 2022, Romania [34]	Retrospective Cohort Multi- Center Study	16	65.1 (range 55 to 69)	7F/9M	16	Bone atrophy	Age > 55 years Nonsmoker Treated with DMLS manufactured subperiosteal implant Equilibrated general and oral health Available bone height $\leq 10$ mm Regenerative bone surgery unwillingness
Van den Borre et al, 2023 Belgium [35]	Retrospective Multi-center	40	Male: 64.6 Female: 65.2	25F/15M	40	Bone atrophy	Patients who underwent bilateral maxillary additively manufactured subperiosteal jaw implant placements at least one year ago Maxillary defect reconstructions were excluded Maxillary severe atrophy (CHA $\geq$ 5)
Vaira et al., 2024, Italy [36]	Case series	17	60.4 Range 48 to 77	15F/2M	30 (13 bilateral)	Bone atrophy	CHA≥ 5
Onică et al., 2024, Romania [37]	Case series	36	61.9 Range 38 to 71	17F/19M	61	Bone atrophy due to severe periodontal disease and failure of conventional implants, which involved ongoing bone resorption around older implants.	<ul> <li>&gt; 60 years or younger with severe bone loss, thin zygomas (&lt;4 mm), or reduced vertical height,</li> <li>Stable general and oral health status;</li> <li>Good oral hygiene;</li> <li>Complete or significantly partial edentulism accompanied by severe bone atrophy</li> <li>Opting out of bone regeneration procedures;</li> <li>Consent to attend postoperative follow-up appointments.</li> </ul>

Van den Borre et al., 2022,	Prospective Multicenter	15	Male 54.4 Female 62.2	7F/8M	15	Bone atrophy	CHA ≥ 5 Consecutive patients Bilateral placement in the maxilla	
Belgium [38]								
Rahlf et al.,	Case series	6	51	3F/3M	6	Cleft lip and palate	CLP-associated deformity Maxillary	
2022,			Range 18 to 68			deformity (CLP)	partial or total edentulism	
Germany [39]								
Mounir et al.,	Observational	5*	27.4		5	Bone atrophy	Anterior maxillary bone defect	
2017,	clinical study		Range 18 to	1F/4M			Less than 3 mm of diameter and 8 mm height of bone volume	
Egypt [29]			55				No systemic disease or oral pathosis that may affect bone healing No previous grafting procedure at the	
							implant site	
Korn et al,	Case series	19	65	9F/10M	20 (1 bilateral)	Bone atrophy due to oral malignancy treatment or	Previous tumor resection No history of failed augmentation	
2021,			Range 30 to 85			aggressive oral lesion	procedure, trauma, or cleft palate	
Germany [40]			83			treatment		
Korn et al,	Case series	10	66	7F/3M	13 (3 bilateral)	Bone atrophy	CHA≥5	
2022			Range 50 to				No head-neck cancer history or previous irradiation	
Germany [41]			90				No cleft lip or palate or trauma history	
Vaira et al.,	Retrospective	36	61.1 years	22F/14M	72	Bone atrophy	CHA≥5	
2024	Multicenter		Range 51 to				Treated with additively manufactured subperiosteal implant	
Italy [42]			71					

\*This study has two groups of implants. Only group 1 (5/10 Ti implants) was included. Group 2 (5/10 PEEK implants) was excluded

 Table 2. Characteristics of implant devices and fixation technique.

AUTHORS YEAR COUNTRY	IMPLANT MATERIAL	MANUFACTURING TECHNIQUE	IMPLANT LOCATION (MAXILLA/MANDIBLE)	IMPLANT DESIGN	IMPLANT SURFACE	IMPLANT FIXATION
Cerea et al., 2018, Italy[30]	Ti Grade V	DMLS (direct metal laser sintering)	Maxilla or mandible (no further information available)	Buccal and lingual arms for implant fixation. Tapered posts for prosthetic cementation	Polished (electroerosion)	Osteosynthesis screws
Cebrián et al., 2022 Spain [31]	Ti	Sinterization	Maxilla	Titanium mesh/plate and prosthetic connecting posts (4 or 6). External hexagonal connection (universal, 4.1 mm)	N.R	Osteosynthesis screws
Dimitroulis et al.,2023, Australia [32]	Ti	Laser sintering	18/21 Maxilla; 3/21 Mandible	Buccal and lingual arms for implant fixation. At least 8 screws buccally and2 or more in lingual/palatal.	N.R.	Osteosynthesis screws (Ø2mm mandible / Ø1.6mm maxilla)
Mangano et al.,2020, Russia [33]	Ti Grade V	DMLS	Posterior mandible	Buccal and lingual arms for implant fixation. Tapered posts for prosthetic cementation	Porous	Osteosynthesis screws Buccal and lingua

Nemtoi et al., 2022, Romania [34]	Ti	DMLS	11/16 Maxilla; 5/16 Mandible	0.7 mm thickness. Arms for fixation with osteosynthesis screws	Rough	Osteosynthesis screws
Van den Borre et al, 2023 Belgium [35]	Ti Grade 23	Additive manufacture (technique not specified in the text)	Maxilla	2-piece implants (bilateral) splinted by the prostheses. On each piece: Fixation vestibular arms (2), prosthetic connecting posts (3)	Porous	Osteosynthesis screws Buccal arms
Vaira et al., 2024, Italy [36]	Ti grade V	SLM	Mandíble	Anchorage framework with holes for multiple osteosynthesis screw	Polished	Osteosynthesis screws (Ø2 mm)
Onică et al., 2024, Romania [37]	Ti64	DMLS	Maxilla 48/61 Mandible 13/61	Buccal and lingual arms for implant fixation with mult-unit posts	N.R.	Osteosynthesis screws (Ø5.5-13mm)
Van den Borre et al., 2022, Belgium [38]	Ti Grade 23	Additive manufacture (technique not specified)	Maxilla	2-piece implants (bilateral) splinted by the prostheses. On each piece: Fixation vestibular arms (2) prosthetic connecting posts (3)	Porous	Osteosynthesis screws Buccal arms
Rahlf et al., 2022, Germany [39]	Ti Grade 4	SLM (selective laser melting)	Maxilla	Anchorage framework with holes for multiple osteosynthesis screw. Two to four connection posts	N.R.	Osteosynthesis screws (Ø1.5 mm)

Mounir et al., 2017, Egypt [29]	Ti Grade 23	EBM (electron beam melting)	Maxilla	Buccal plate/mesh, buccal holes for the osteosynthesis screws (Ti implants meshed with 2.3 mm holes) and cylindric posts (3 to 6) for prosthetic connection	Rough (acid-etching)	Osteosynthesis screws (Ø2 mm)
Korn et al, 2021, Germany [40]	Ti Grade 23	SLM	Maxilla	Anchorage framework with holes for multiple osteosynthesis screw. Four connection posts	N.R.	Osteosynthesis screws (Ø1.5–2 mm)
Korn et al, 2022 Germany [41]	Ti Grade 23	SLM	Maxilla	Anchorage framework with holes for multiple osteosynthesis screw. Two to four connection posts	N.R.	Osteosynthesis screws (Ø1.2–2 mm)
Vaira et al., 2024 Italy [42]	Ti Grade V	SLM	Maxilla	Two arms with holes for osteosynthesis screws: 1 arm nasomaxillary pillar and 1 maxillomalar pillar, extending to the anterior face of the zygomatic arch, equipped with multiunit abutments.	N.R	Osteosynthesis screws (Ø2-2,3mm)

AUTHORS YEAR COUNTRY	REHABILITATION TYPE (PARTIAL / FULL- ARCH)	PROSTHESIS TYPE (FIXED / REMOVABLE)	PROVISIONAL PROSTHESIS (USE & FEATURES)	PROSTHESIS FIXATION	PROSTHESIS IMPRESSION TECHNIQUE	DEFINITIVE PROSTHESIS
Cerea et al., 2018, Italy[30]	Full-arch or partial	Fixed	Yes. Fixed acrylic resin prosthesis. Within 48 h after surgery	Cemented	Analogical (polyvinylsiloxane)	CAD/CAM metallic suprastructure veneered in ceramic. Delivered after 3–4 months
Cebrián et al., 2022 Spain [31]	Full-arch	Fixed	Yes. Two weeks after surgery	Screw-retained. 4 or 6 connecting posts	Analogical (open tray)	Metal (CAD/CAM) suprastructure veneered with porcelain. Delivered after 2 months
Dimitroulis et al.,2023, Australia [32]	18/21 Full-arch; 3/21 partial (maxillary)	Fixed	Yes. CAD/ CAM Ti suprastructure and cemented acrylic overlay	Screw-retained	N.R.	Delivered after 2 to 6 months
Mangano et al.,2020, Russia [33]	Partial	Fixed	Yes 2 sets Milled in PMMA	Cemented	Digital Intraoral scanner	Zr framework Delivered after 2 months
Nemtoi et al., 2022, Romania [34]	14/16 full-arch 2/16 partial	N.R.	Yes. After 12h surgery. Fixed acrylic resin prosthesis	Screw-retained	N.R.	Delivered after 6 months

**Table 3**. Prosthetic rehabilitation; characteristics of temporary and definitive prosthesis

Van den Borre et al, 2023 Belgium [35]	Full-arch	Both	N.R.	Screw-retained. 6 connecting posts	N.R.	Fixed or removable (no further
-						information available
Vaira et al.,	4/17 Partial	Fixed	Yes. 10 days after	Cemented	Digital	Delivered after 6
2024, Italy [36]	13/17 Full-arch		surgery.			months
Onică et al.,	Partial 13/61	Fixed	Yes. 7 days after surgery.	Screw-retained	Analogical/Digital	Delivered after 6-12
2024, Romania [37]	Full-arch 48/61					months
Van den Borre et al.,	Full-arch	Both	Yes. Additively	Screw-retained. 6	N.R.	Delivered after 2
2022,Belgium [38]			manufactured	connecting posts		months
Rahlf et al.,	2/6 Partial	Removable	1/6 provisional prosthesis	N.R	N.R.	N.R. 5/6 implants
2022,Germany [39]	4/6 Full-arch					loaded
Mounir et al.,	Partial	Fixed	Acrylic bridges.	Cemented	N.R.	Delivered after 1
2017,Egypt [29]			Delivered after 1 month at least			month
			at foast			at least
Korn et al, 2021, Germany [40]	Full-arch	N.R.	N.R.	N.R.	Analogical/Digital	11/14 loaded implants
Korn et al, 2022, Germany [41]	N.R.	Fixed/Removable	N.R.	N.R.	N.R.	N.R.
Vaira et al., 2024 Italy [42]	Full-arch	Fixed	Yes. Right after surgery.	Screw-retained	N.R.	Delivered after 6 months.

AUTHORS YEAR COUNTRY	SURGERY TIME (MEAN)	LOCAL OU GENERAL	FOLLOW- UP (MONTHS)	IMPLANT SURVIVAL	POST-OP	IMPLANT FITTING	COMPLICATIONS
Cerea et al., 2018, Italy[30]	N.R.	Local anesthesia infiltration with 4% articaine 1:100,000 adrenaline	24	95.8%	Amoxicillin plus clavulanic acid 1g/12h/6d ibuprofen 600mg for 2-3 days. 0.12% chlorhexidine mouth rinse 2-3x day for 5 days.	N.R.	3/70 failure due to infection 4/70 postoperative pain/ discomfort/swelling 1/70 recurrent infections 4/70 fracture of provisional prosthesis 2/70 ceramic chipping in the definitive prosthesis
Cebrián et al., 2022 Spain [31]	N.R.	General anesthesia Infiltration with articaine 1:200.000 epinephrine	Mean: 20 Range: 9 to 38	100%	Amoxicillin/clavulanic acid 1 g/8 h/7 days; 0.12% chlorhexidine mouthwashes, 2-3x a day, during the first week	N.R.	No complications reported
Dimitroulis et al.,2023, Australia [32]	N.R.	General anesthesia	Mean: 22.1 range: 5 to 57	95% (85.7% success rate)	N.R.	Satisfactory 21/21	<ul> <li>1/21 Failure (explanted because chronic pain)</li> <li>4/21 Salvaged (replacing exposed frames or adding more bone screws)</li> <li>2/21 Failure (exposure of the framework)</li> </ul>

**Table 4**. Follow-up time, surgery characteristics and summary of clinical outcomes

Mangano et al.,2020, Russia [33]	44.3 ± SD 19.4	Local anaesthesia 4% articaine 1:100,000 adrenaline	12	100%	Amoxicillin plus clavulanic acid 1 g/12 h/6d ibuprofen 600 mg 3- 2d and 0.12% chlorhexidine, 2-3x per day, for 5-6d	Mean rating: 7 out of 10 Satisfactory 8/10 Insufficient 2/10 *adapted during surgery and placed	<ul> <li>1/10 patient immediate</li> <li>postoperative complications</li> <li>(pain, discomfort,</li> <li>swelling)</li> <li>2/10 patient late</li> <li>complications</li> <li>(provisional</li> <li>restoration fracture)</li> </ul>
Nemtoi et al., 2022, Romania [34]	86	Local anaesthesia	12	93%	N.R.	5/16 not fully satisfactory Mean satisfaction rate: 4/5	3/16 bleeding 6/16 implant exposure 1/16 implant failure 1/16 fracture of temporary prosthesis
Van den Borre et al, 2023 Belgium [35]	N.R.	N.R.	30.1	100%	N.R.	N.R.	12/40 postoperative inflammation (i.e., swelling, marked redness,pain) 6/40 apparent soft tissue infection, drainage, exploration and/or mechanical debridement needed 3/40 required one connecting post removaldue to persistentand uncontrollable, infection 26/40 Partial exposure of the arms 1/40 Mobility of the implant (> 1 mm)

Vaira et al., 2024, Italy [36]	57.5	Local anesthesia, articaine with 1:100,000 epinephrine	Mean: 22.5	100%	Amoxicillin + clavulanic acid 1 g twice daily for 6	1/17 Unsatisfactory	6/17 Temporary hypoesthesia (resolved)
Italy [36]		epinephrine			days and analgesics.		10/17 Discomfort while chewing with the provisional prosthesis
							Bleeding on probing in 10% of the abutments over 2 years
Onică et al., 2024, Romania [37]	N.R.	Local anesthesia, articaine 4% with 1:100,000 epinephrine	72	25%	For the first week after surgery, Amoxicillin + clavulanic acid, analgesics, anti- inflammatories and 0.12% chlorhexidine	15/36 Infection, pain, discomfort, and mobility	15/36 Infection, pain, discomfort, and mobility requiring implant removal 12/36 Under observation
Van den Borre et al., 2022,Belgium	N.R.	Local or general anesthesia	12	100%	N.R.	N.R.	No complications reported
[38]							
Rahlf et al.,	146	General anaesthesia	Mean: 18.2	100%	During surgery, either 10 million units of penicillin or 600 mg of clindamycin IV.	N.R.	6/6 Chronic mucositis
2022,Germany [39]							3/6 Exposure of the structure around the abutments

Mounir et al., 2017,Egypt [29]	N.R.	Local anesthesia mepivacaine 2% with 1:100,000 adrenaline	12	100%	Ice pack for 10 min every 30 min for 24 h; amoxicillin–clavulanic acid for 10 days; chlorhexidine gluconate 0.1% mouthwash for 14d.	N.R.	1/5 wound dehiscence and exposure of the implant. Fully covered after removal of uncovered rim of the implant 5/5 Ti implants showed 1–2 mm exposure of the platform around the posts.
Korn et al, 2021, Germany [40]	127	N.R.	Mean 26	100%	N.R.	N.R.	1/20 severe infection 1/20 exposed screws needed remotion 9/20 Exposure of the framework
Korn et al, 2022, Germany [41]	135	N.R.	Mean: 8.2	100%	N.R.	N.R.	Infection 1/10 patients Exposure of the framework 2/10 patients Screw-loss 1/10 patients
Vaira et al., 2024 Italy [42]	89.4	Local anesthesia articaine with 1:100 000 adrenaline; superficial intravenous sedation with diazepam	30.1	100%	Amoxicillin with clavulanic acid, 1 g twice daily for a duration of 6 days); pain relief medication	N.R.	<ul> <li>7/36 Exposure metal framework</li> <li>1/36 Infection w/ screw mobility</li> <li>4/36 Edema treated with corticosteroids</li> <li>1/36 Fracture of the provisional prosthesis</li> </ul>

#### **Complication rates**

After a mean follow-up time of 22.9 months (mean range 1 to 74 months), 93% of implants were in function (20 failures reported). In 2 studies [32-33] including 19 implants (6.2%) no complications were reported. Post-operative complications (pain, discomfort, bleeding, swelling) were reported in 45 patients (14.7%), while 27 patients (8.8%) suffered from biological complications such as soft tissue infection or persistent infection (in 2 patients (0.6%) exposed screws had to be removed) and partial exposure of the metal frame was present in 66 implants (1.9%).

In one study [30] temporary hypoesthesia of the innervation area of the mental nerve was reported for 6/17 implants and recovered completely in all cases in an average of 3.2 weeks. The use of a provisional prosthesis was reported in 225 (73,7%) patients. Mechanical complications such as fracture of the interim prosthesis was reported in 8 patients (2.6%) Implant fitting during surgery was assessed in 5/14 studies including 77 implants and rated as not satisfactory in 23 (30%).

#### Discussion

This review synthesized data from 14 studies involving a total of 383 subperiosteal implants placed in 305 patients, with an average age of 59.9 years-old. The studies varied in design, including cohort studies and case series, and focused primarily on implants used to address bone atrophy, particularly in cases of Cawood-Howell atrophy type V or higher. All the implants were manufactured from titanium alloys and employed advanced additive manufacturing techniques such as Direct Metal Laser Sintering (DMLS) and Selective Laser Melting (SLM). The analysis highlighted significant variability in surgical protocols, postoperative care and prosthetic rehabilitation approaches. Even though, the implants demonstrated a high success rate of 93% remaining functional after a mean follow-up of 22.94 months. Most reported complications were biological. Among these, partial framework exposure was the most common occurrence, yet it appeared to have no significant impact on short-term survival rates. Other frequent complications included infections and prosthesis fractures. There was a significantly higher number of implants in the maxilla compared to the mandible (282:31). A significant proportion of the studies employed a uniform design concept for manufacturing.

Despite the issues associated with traditional subperiosteal implants, some researchers have reported success rates extending from 30 to 50 years [43,44]. These authors suggested that such long-term success might be attributed to factors such as precise patient selection, optimal design, proper implantation of the framework, and diligent patient cooperation and maintenance. With ongoing advancements in digital technology, it is expected that success rates will continue to improve. When comparing the findings of our review with those reported by Anitua et al. [45] and El-Sawy and Hegazy [46], some differences and similarities emerge. Our study reports a 93% success rate for implants after a mean follow-up of 22.9 months, which is slightly lower than the 97.8% success rate observed by Anitua et al. and higher than the 87.7% reported by El-Sawy and Hegazy. This small variation in success rates may be attributed to the heterogeneity within the studies included in the reviews.

Recent developments in CT scanning technology and image processing software have significantly enhanced the accuracy of virtual 3D model creation. Innovations in design and manufacturing methods—such as selective laser melting, electron beam melting, direct metal laser sintering, 3D printing, and CAD-CAM—have expanded the use of CT imaging from merely diagnostic applications to surgical planning and the creation of patient-specific implants. These advancements have reduced treatment durations and improved outcomes, including implant fitting, which is crucial for ensuring proper adaptation of the implant. Effective implant fitting not only enhances the accuracy of implant placement but also reduces surgical time, thereby minimizing the risk of complications [47,48]

Bone implant fitting during surgery was assessed in 64 implants and was satisfactory in most of the cases, however, the method of rating of this outcome relied on personal feedback, which could be subjective. Dimitroulis et al. [32] found that in certain cases, the accuracy of the device fit to the bone was suboptimal, particularly when there was a prolonged interval (i.e., over 3 months) between the CT scan and the delivery of the subperiosteal frame, which was due to further bone remodeling. He also noted that if the CT slices exceeded 1 mm in thickness, the accuracy and tolerance of the device were compromised.

The analysis of complications associated with subperiosteal implants reveals several key issues that impact overall success rates. The primary complications found in our study werebiological, such asdehiscence and framework exposure.). Partial framework exposure was the most frequently reported issue This complication, while common, did not significantly affect short-term survival rates, indicating that the implants remained functional despite the exposure. According to most authors, the biological complication did not affect the patient's comfort, chewing, or speech, the stability of the prosthesis and this seems not to conditionate

the survival in the short-term [48]. One author [42] suggest a new design in full-arch rehabilitation, with two separate implants, that could allow to manage one operative field at a time, reduce bleeding and in case of framework exposure or infeccion, only the affected part would be removed. Another author [32] suggests that major design modifications, which significantly reduce the extent of the metal frame covering the underlying alveolar bone, can effectively address the issue of frame exposure and also the importance of preserve keratinized gingiva around each post, avoid sacrificing excess gingival tissue to expose the posts. Excess keratinized tissue will naturally adapt around the posts as the prosthesis is fitted [33,46]. Recent use of mucosal and connective tissue grafts at the base of each post has significantly decreased the exposure of the metal framework. Given the unpredictability of soft tissue thickness and contours, authors advise to delay the construction of the final dental prosthesis for at least six weeks to allow for proper soft tissue healing and remodeling [32].

The outcomes related to health of the surrounding soft tissue has been significantly under-researched; however, according to Van den Borre et al. [49] a thin gingival biotype and the presence of mucositis were identified as risk factors for recession and exposure of the implant's framework. The author also found that although not statistically significant, smokers exhibited a nearly sevenfold increased risk of developing recession compared to non-smokers.

Post-operative issues such as pain, discomfort, and swelling are typical following any surgical procedure but generally resolve quickly. The mechanical complications were primarily related to prosthetic fractures. When in use, the interim prosthesis was fractured in 8 patients (2.6%) and 4–6 prosthetic posts were preferred in most studies. Since no additional information is available to investigate the reasons, it is suggested that modifications to the post design, including a reduction to only 4 posts in a full arch case and the use of conical shapes instead of

cylindrical posts, significantly simplified the insertion path and proper seating of the dental prosthesis onto the frame. This adjustment can make it easier for the surgeon to attach the provisional prosthetic teeth during the operation, eliminating the need for help from a restorative dentist or prosthodontist [29]. No differences in clinical performance between

cemented and screw-retained fixed prostheses were observed. However, this does not imply that the choice of retention system is clinically insignificant. From a technical perspective, screw-retained prostheses provide a key advantage in terms of retrievability. For patients who

are at risk or have a history of malignancy or soft tissue complications, screw-retained prostheses facilitate the necessary periodic inspection of the tissues beneath fixed rehabilitations [34].

Limited information on practices in anesthesia and postoperative care is available on the literature. Local anesthesia was used in 50% of cases, general anesthesia in three studies, and was unspecified in three. Postoperative management varied across the studies: seven studies administered antibiotics (amoxicillin with clavulanic acid), four used anti-inflammatory medications, and five employed 0.12% chlorhexidine rinses. Additionally, one study utilized intravenous penicillin or clindamycin, while another incorporated ice therapy in the postoperative regimen. Medication and care details were not provided in six studies. Surgical duration was reported in half of the studies, with a mean time of 103.1 minutes. This variation highlights the need for more standardized protocols to improve treatment outcomes.

This study features a broad search strategy, which included literature without restrictions on publication date and including recent research from the last seven years, with three articles from the current year. Nevertheless, the significant heterogeneity among study designs and methodologies, combined with variations in reporting practices and postoperative management, hindered the ability to perform a meta-analysis and impacted the consistency of the findings. The relatively short follow-up periods across many studies prevent definitive conclusions about the long-term outcomes of subperiosteal implant rehabilitations. more conclusive and reliable insights into the effectiveness and durability of these implants.

#### Conclusion

Based on the results of this review, customized subperiosteal implants (CSI) manufactured with digital technology show promising short-term outcomes. However, efforts must be focused on minimizing biological complications associated with these implants. To better understand their impact on tissues, it is essential to conduct longer-term prospective studies with larger sample sizes. Successful treatment outcomes are heavily reliant on precise design, accurate fitting, effective fixation, and thorough patient selection and maintenance.

### References

1. Goldberg NI, Gershkoff A. The implant lower denture. Dent Dig. 1949;55:490-4.

2. Buser D, Sennerby L, De Bruyn H. Modern implant dentistry based on osseointegration: 50 years of progress, current trends and open questions. Periodontol 2000. 2017;73:7–21.

3. Moore DJ, Hansen PA. A descriptive 18-year retrospective review of subperiosteal implants for patients with severely atrophied edentulous mandibles. J Prosthet Dent. 2004;92:145–50.

4. Gore D, Frazer RQ, Kovarik RE, Yepes JE. Vitallium. J Long Term Eff Med Implants. 2005;15:673–86.

5. Silvestri KD, Carlotti AE. Subperiosteal implant: serving the dental profession for over 50 years. R I Dent J. 1995;28:11–3, 23.

6. Linkow LI, Ghalili R. Critical design errors in maxillary subperiosteal implants. J Oral Implantol. 1998;24:198–205.

7. Weiss CM, Reynolds T. A collective conference on the utilization of subperiosteal implants in implant dentistry. J Oral Implantol. 2000;26:127–8.

8. Venet L, Perriat M, Mangano FG, Fortin T. Horizontal ridge reconstruction of the anterior maxilla using customized allogeneic bone blocks with a minimally invasive technique - a case series. BMC Oral Health. 2017;17:146.

9. Wessing B, Lettner S, Zechner W. Guided Bone Regeneration with Collagen Membranes and Particulate Graft Materials: A Systematic Review and Meta-Analysis - PubMed. Int J Oral Maxillofac Implants [Internet]. 2017 [cited 2024 Aug 7]; Available from: https://pubmed.ncbi.nlm.nih.gov/28938035/

10. Karan NB, Akinci HO. A Novel Approach for Horizontal Augmentation of Posterior Maxilla Using Ridge Split Technique. J Craniofac Surg. 2019;30:1584–8.

11. Tolstunov L, Hamrick JFE, Broumand V, Shilo D, Rachmiel A. Bone Augmentation Techniques for Horizontal and Vertical Alveolar Ridge Deficiency in Oral Implantology. Oral Maxillofac Surg Clin N Am. 2019;31:163–91.

12. Mangano C, Sinjari B, Shibli JA, Mangano F, Hamisch S, Piattelli A, et al. A Human Clinical, Histological, Histomorphometrical, and Radiographical Study on Biphasic HA-Beta-TCP 30/70 in Maxillary Sinus Augmentation. Clin Implant Dent Relat Res. 2015;17:610–8.

13. Bechara S, Kubilius R, Veronesi G, Pires JT, Shibli JA, Mangano FG. Short (6-mm) dental implants versus sinus floor elevation and placement of longer (≥10-mm) dental implants: a randomized controlled trial with a 3-year follow-up. Clin Oral Implants Res. 2017;28:1097–107.

14. Mangano F, Shibli JA, Sammons RL, Veronesi G, Piattelli A, Mangano C. Clinical outcome of narrow-diameter (3.3-mm) locking-taper implants: a prospective study with 1 to 10 years of follow-up. Int J Oral Maxillofac Implants. 2014;29:448–55.

15. Asawa N, Bulbule N, Kakade D, Shah R. Angulated implants: an alternative to bone augmentation and sinus lift procedure: systematic review. J Clin Diagn Res JCDR. 2015;9:ZE10-13.

16. Al-Thobity AM, Wolfinger GJ, Balshi SF, Flinton RJ, Balshi TJ. Zygomatic implants as a rehabilitation approach for a severely deficient maxilla. Int J Oral Maxillofac Implants. 2014;29:e283-289.

17. Balshi TJ, Wolfinger GJ, Slauch RW, Balshi SF. A retrospective comparison of implants in the pterygomaxillary region: implant placement with two-stage, single-stage, and guided surgery protocols. Int J Oral Maxillofac Implants. 2013;28:184–9.

18. Esposito M, Grusovin MG, Felice P, Karatzopoulos G, Worthington HV, Coulthard P. The efficacy of horizontal and vertical bone augmentation procedures for dental implants - a Cochrane systematic review. Eur J Oral Implantol. 2009;2:167–84.

19. Joda T, Zarone F, Ferrari M. The complete digital workflow in fixed prosthodontics: a systematic review - PubMed. [cited 2024 Aug 8]; Available from: https://pubmed.ncbi.nlm.nih.gov/28927393/

20. Surovas A. A digital workflow for modeling of custom dental implants. 3D Print Med. 2019;5:9.

21. Carnicero A, Peláez A, Restoy-Lozano A, Jacquott I, Perera R. Improvement of an additively manufactured subperiosteal implant structure design by finite elements based topological optimization. Sci Rep. 2021;11:15390.

22. Jacobs R, Salmon B, Codari M, Hassan B, Bornstein MM. Cone beam computed tomography in implant dentistry: recommendations for clinical use - PubMed. BMC Oral Health [Internet]. [cited 2024 Aug 8]; Available from: https://pubmed.ncbi.nlm.nih.gov/29764458/

23. Mangano FG, Hauschild U, Veronesi G, Imburgia M, Mangano C, Admakin O. Trueness and precision of 5 intraoral scanners in the impressions of single and multiple implants: a comparative in vitro study. BMC Oral Health. 2019;19:101.

24. Zarone F, Di Mauro MI, Ausiello P, Ruggiero G, Sorrentino R. Current status on lithium disilicate and zirconia: a narrative review. BMC Oral Health. 2019;19:134.

25. Hoang D, Perrault D, Stevanovic M, Ghiassi A. Surgical applications of threedimensional printing: a review of the current literature & how to get started. Ann Transl Med. 2016;4:456.

26. Van den Borre C, Rinaldi M, De Neef B, Loomans NAJ, Nout E, Van Doorne L, et al. Radiographic Evaluation of Bone Remodeling after Additively Manufactured Subperiosteal Jaw Implantation (AMSJI) in the Maxilla: A One-Year Follow-Up Study. J Clin Med. 2021;10:3542.

27. Gellrich N-C, Korn P, Jehn P, Neuhaus M, Lentge F, Rahlf B. Exceptional Cases Demand Exceptional Personalized Solutions: The Next Level in Dental Rehabilitation. J Pers Med. 2024;14:294.

28. Elsawy MA, ELgamal ME, Ahmed WM, El-Daker MA, Hegazy SA. Polyetheretherketone subperiosteal implant retaining a maxillary fixed prosthesis: A case series. J Prosthet Dent. 2022;S0022-3913(22)00554-6.

29. Mounir M, Atef M, Abou-Elfetouh A, Hakam MM. Titanium and polyether ether ketone (PEEK) patient-specific sub-periosteal implants: two novel approaches for rehabilitation of the severely atrophic anterior maxillary ridge. Int J Oral Maxillofac Surg. 2018;47:658–64.

30. Cerea M, Dolcini GA. Custom-Made Direct Metal Laser Sintering Titanium Subperiosteal Implants: A Retrospective Clinical Study on 70 Patients. BioMed Res Int. 2018;2018:5420391.

31. Cebrián Carretero JL, Del Castillo Pardo de Vera JL, Montesdeoca García N, Garrido Martínez P, Pampín Martínez MM, Aragón Niño I, et al. Virtual Surgical Planning and Customized Subperiosteal Titanium Maxillary Implant (CSTMI) for Three Dimensional Reconstruction and Dental Implants of Maxillary Defects after Oncological Resection: Case Series. J Clin Med. 2022;11:4594.

32. Dimitroulis G, Gupta B, Wilson I, Hart C. The atrophic edentulous alveolus. A preliminary study on a new generation of subperiosteal implants. Oral Maxillofac Surg. 2023;27:69–78.

33. Mangano C, Bianchi A, Mangano FG, Dana J, Colombo M, Solop I, et al. Custom-made 3D printed subperiosteal titanium implants for the prosthetic restoration of the atrophic posterior mandible of elderly patients: a case series. 3D Print Med. 2020;6:1.

34. Nemtoi A, Covrig V, Nemtoi A, Stoica G, Vatavu R, Haba D, et al. Custom-Made Direct Metal Laser Sintering Titanium Subperiosteal Implants in Oral and Maxillofacial Surgery for Severe Bone-Deficient Patients-A Pilot Study. Diagn Basel Switz. 2022;12:2531.

35. Van den Borre C, De Neef B, Loomans NAJ, Rinaldi M, Nout E, Bouvry P, et al. Patient Satisfaction and Impact on Oral Health after Maxillary Rehabilitation Using a Personalized Additively Manufactured Subperiosteal Jaw Implant (AMSJI). J Pers Med. 2023;13:297.

36. Vaira LA, Biglio A, Favro A, Salzano G, Abbate V, Lechien JR, et al. Implant-prosthetic rehabilitation of the atrophic posterior mandible with additively manufactured custom-made subperiosteal implants: a cohort study. Int J Oral Maxillofac Surg. 2024;53:533–40.

37. Onică N, Budală DG, Baciu E-R, Onică CA, Gelețu GL, Murariu A, et al. Long-Term Clinical Outcomes of 3D-Printed Subperiosteal Titanium Implants: A 6-Year Follow-Up. J Pers Med. 2024;14:541.

38. Van den Borre C, Rinaldi M, De Neef B, Loomans N a. J, Nout E, Van Doorne L, et al. Patient- and clinician-reported outcomes for the additively manufactured sub-periosteal jaw implant (AMSJI) in the maxilla: a prospective multicentre one-year follow-up study. Int J Oral Maxillofac Surg. 2022;51:243–50.

39. Rahlf B, Korn P, Zeller A-N, Spalthoff S, Jehn P, Lentge F, et al. Novel approach for treating challenging implant-borne maxillary dental rehabilitation cases of cleft lip and palate: a retrospective study. Int J Implant Dent. 2022;8:6.

40. Korn P, Gellrich N-C, Jehn P, Spalthoff S, Rahlf B. A New Strategy for Patient-Specific Implant-Borne Dental Rehabilitation in Patients With Extended Maxillary Defects. Front Oncol. 2021;11:718872.

41. Korn P, Gellrich N-C, Spalthoff S, Jehn P, Eckstein F, Lentge F, et al. Managing the severely atrophic maxilla: Farewell to zygomatic implants and extensive augmentations? J Stomatol Oral Maxillofac Surg. 2022;123:562–5.

42. Vaira LA, Biglio A, Roy M, Salzano G, Troise S, Abbate V, et al. Full-arch rehabilitation of severely atrophic maxilla with additively manufactured custom-made subperiosteal implants: A multicenter retrospective study. J Cranio-Maxillo-fac Surg Off Publ Eur Assoc Cranio-Maxillo-fac Surg. 2024;S1010-5182(24)00198-7.

43. Linkow L, Iyer S, Piermatti J. The World's Longest Functioning Implant: A Verified Case Report. J Oral Implantol. 2023;49:271–8.

44. Bodine RL, Yanase RT, Bodine A. Forty years of experience with subperiosteal implant dentures in 41 edentulous patients. J Prosthet Dent. 1996;75:33–44.

45. Anitua E, Eguia A, Staudigl C, Alkhraisat MH. Clinical performance of additively manufactured subperiosteal implants: a systematic review. Int J Implant Dent. 2024;10:4.

46. A El-Sawy M, A Hegazy S. Subperiosteal implants constructed with digital technology: A systematic review. Oral Maxillofac Surg. 2024;

47. Fokas G, Vaughn VM, Scarfe WC, Michael M Michael M Bornstein. Accuracy of linear measurements on CBCT images related to presurgical implant treatment planning: A systematic review - PubMed. Clin Oral Implants Res [Internet]. [cited 2024 Aug 8]; Available from: https://pubmed.ncbi.nlm.nih.gov/30328204/

48. Mommaerts MY. Evolutionary steps in the design and biofunctionalization of the additively manufactured sub-periosteal jaw implant "AMSJI" for the maxilla. Int J Oral Maxillofac Surg. 2019;48:108–14.

49. Van den Borre C, De Neef B, Loomans NAJ, Rinaldi M, Nout E, Bouvry P, et al. Soft Tissue Response and Determination of Underlying Risk Drivers for Recession and Mucositis after AMSJI Implantation in the Maxilla. Int J Oral Maxillofac Implants. 2024;39:302–9.

### 3 CONCLUSÃO

Os implantes subperiosteais têm sido utilizados por décadas, porém, na década de 1960, com a descoberta da osseointegração, perderam relevância entre os clínicos devido ao desempenho clínico insatisfatório. Os avanços tecnológicos e ampliação dos recursos digitais trouxeram uma nova perspectiva para esses implantes. Com base nos estudos disponíveis, que são predominantemente observacionais, os implantes subperiosteais fabricados com design CAD e técnicas de manufatura aditiva mostraram uma taxa de sobrevivência satisfatória no curto prazo. A exposição parcial do implante foi a complicação mais comum relatada, seguida por complicações pós-operatórias, infecção de tecidos moles e fraturas de próteses provisórias. Embora novos designs de implantes subperiosteais possam ajudar a prevenir algumas dessas complicações, é essencial fortalecer a evidência por meio de novos estudos clínicos para confirmar esses achados e garantir a eficácia e segurança desses implantes a longo prazo.

Contudo, mais pesquisas são necessárias para avaliar a taxa de sucesso e o comportamento clínico desses implantes no médio e longo prazo.

### REFERÊNCIAS

A EL-SAWY, M.; A HEGAZY, S. Subperiosteal implants constructed with digital technology: A systematic review. **Oral and Maxillofacial Surgery**, [s. l.], 2024.

AGHALOO, T. L.; MOY, P. K. Which hard tissue augmentation techniques are the most successful in furnishing bony support for implant placement?. **The International Journal of Oral & Maxillofacial Implants**, [s. l.], v. 22 Suppl, p. 49–70, 2007.

ANITUA, E.; BEGOÑA, L.; ORIVE, G. Clinical evaluation of split-crest technique with ultrasonic bone surgery for narrow ridge expansion: status of soft and hard tissues and implant success. **Clinical Implant Dentistry and Related Research**, [s. l.], v. 15, n. 2, p. 176–187, 2013.

BAAS, E. M. *et al.* Patient discomfort and other side effects after bilateral sagittal split osteotomy or distraction osteogenesis of the mandible: a randomized clinical trial. **International Journal of Oral and Maxillofacial Surgery**, [s. l.], v. 44, n. 9, p. 1119–1124, 2015.

BODINE, R. L.; YANASE, R. T.; BODINE, A. Forty years of experience with subperiosteal implant dentures in 41 edentulous patients. **The Journal of Prosthetic Dentistry**, [s. l.], v. 75, n. 1, p. 33–44, 1996.

BRÅNEMARK, P.-I. *et al.* Zygoma fixture in the management of advanced atrophy of the maxilla: technique and long-term results. Scandinavian Journal of Plastic and Reconstructive Surgery and Hand Surgery, [s. l.], v. 38, n. 2, p. 70–85, 2004.

CEBRIÁN CARRETERO, J. L. *et al.* Virtual Surgical Planning and Customized Subperiosteal Titanium Maxillary Implant (CSTMI) for Three Dimensional Reconstruction and Dental Implants of Maxillary Defects after Oncological Resection: Case Series. **Journal of Clinical Medicine**, [*s. l.*], v. 11, n. 15, p. 4594, 2022.

CEREA, M.; DOLCINI, G. A. Custom-Made Direct Metal Laser Sintering Titanium Subperiosteal Implants: A Retrospective Clinical Study on 70 Patients. **BioMed Research International**, [s. l.], v. 2018, p. 5420391, 2018.

CHRCANOVIC, B. R.; ABREU, M. H. N. G. Survival and complications of zygomatic implants: a systematic review. **Oral and Maxillofacial Surgery**, [s. l.], v. 17, n. 2, p. 81–93, 2013.

COLOMBO, M. *et al.* Clinical applications and effectiveness of guided implant surgery: a critical review based on randomized controlled trials. **BMC oral health**, [s. l.], v. 17, n. 1, p. 150, 2017.

DIMITROULIS, G. *et al.* The atrophic edentulous alveolus. A preliminary study on a new generation of subperiosteal implants. **Oral and Maxillofacial Surgery**, [s. l.], v. 27, n. 1, p. 69–78, 2023.

DUMITRESCU, A. et al. Association between Cone-Beam Computed Tomography and Histological and Immunohistochemical Features in Periapical Lesions Correlated with

Thickened Maxillary Sinus Mucosa. **Medicina (Kaunas, Lithuania)**, [s. l.], v. 57, n. 8, p. 840, 2021.

ESPOSITO, M.; ARDEBILI, Y.; WORTHINGTON, H. V. Interventions for replacing missing teeth: different types of dental implants. **The Cochrane Database of Systematic Reviews**, [*s. l.*], n. 7, p. CD003815, 2014.

HERCE-LÓPEZ, J. *et al.* Customized Subperiosteal Implants for the Rehabilitation of Atrophic Jaws: A Consensus Report and Literature Review. **Biomimetics (Basel, Switzerland)**, [*s. l.*], v. 9, n. 1, p. 61, 2024.

KORN, P. *et al.* A New Strategy for Patient-Specific Implant-Borne Dental Rehabilitation in Patients With Extended Maxillary Defects. **Frontiers in Oncology**, [*s. l.*], v. 11, p. 718872, 2021.

KORN, P. *et al.* Managing the severely atrophic maxilla: Farewell to zygomatic implants and extensive augmentations?. Journal of Stomatology, Oral and Maxillofacial Surgery, [s. l.], v. 123, n. 5, p. 562–565, 2022.

LINKOW, L. I. Use of a tripodal mandibular subperiosteal implant with ramus hinges for facial asymmetry. **The Journal of Oral Implantology**, [s. l.], v. 26, n. 2, p. 120–123, 2000.

LINKOW, L. I.; GHALILI, R. Critical design errors in maxillary subperiosteal implants. **The Journal of Oral Implantology**, [s. l.], v. 24, n. 4, p. 198–205, 1998.

LINKOW, L. I.; GHALILI, R. Ramus hinges for excessive movements of the condyles: a new dimension in mandibular tripodal subperiosteal implants. **The Journal of Oral Implantology**, [*s. l.*], v. 25, n. 1, p. 11-17, 1999.

LINKOW, L.; IYER, S.; PIERMATTI, J. The World's Longest Functioning Implant: A Verified Case Report. **The Journal of Oral Implantology**, [s. l.], v. 49, n. 3, p. 271–278, 2023.

MALÓ, P.; RANGERT, B.; NOBRE, M. All-on-4 immediate-function concept with Brånemark System implants for completely edentulous maxillae: a 1-year retrospective clinical study. **Clinical Implant Dentistry and Related Research**, [s. l.], v. 7 Suppl 1, p. S88-94, 2005.

MANGANO, C. *et al.* A Human Clinical, Histological, Histomorphometrical, and Radiographical Study on Biphasic HA-Beta-TCP 30/70 in Maxillary Sinus Augmentation. **Clinical Implant Dentistry and Related Research**, [*s. l.*], v. 17, n. 3, p. 610–618, 2015.

MANGANO, C. *et al.* Custom-made 3D printed subperiosteal titanium implants for the prosthetic restoration of the atrophic posterior mandible of elderly patients: a case series. **3D Printing in Medicine**, [*s. l.*], v. 6, n. 1, p. 1, 2020.

MANGANO, F. G. *et al.* Immediate, non-submerged, root-analogue direct laser metal sintering (DLMS) implants: a 1-year prospective study on 15 patients. Lasers in Medical Science, [s. *l.*], v. 29, n. 4, p. 1321–1328, 2014.

MARTU, C. *et al.* Odontogenic Sinusitis: From Diagnosis to Treatment Possibilities-A Narrative Review of Recent Data. **Diagnostics (Basel, Switzerland)**, [s. l.], v. 12, n. 7, p. 1600, 2022.

MOUNIR, M. *et al.* Titanium and polyether ether ketone (PEEK) patient-specific subperiosteal implants: two novel approaches for rehabilitation of the severely atrophic anterior maxillary ridge. **International Journal of Oral and Maxillofacial Surgery**, [*s. l.*], v. 47, n. 5, p. 658–664, 2018.

NEMTOI, Alexandru *et al.* Custom-Made Direct Metal Laser Sintering Titanium Subperiosteal Implants in Oral and Maxillofacial Surgery for Severe Bone-Deficient Patients-A Pilot Study. **Diagnostics (Basel, Switzerland)**, [*s. l.*], v. 12, n. 10, p. 2531, 2022.

ONICĂ, N. *et al.* Long-Term Clinical Outcomes of 3D-Printed Subperiosteal Titanium Implants: A 6-Year Follow-Up. **Journal of Personalized Medicine**, [*s. l.*], v. 14, n. 5, p. 541, 2024.

RAHLF, B. *et al.* Novel approach for treating challenging implant-borne maxillary dental rehabilitation cases of cleft lip and palate: a retrospective study. **International Journal of Implant Dentistry**, [*s. l.*], v. 8, n. 1, p. 6, 2022.

ROCCHIETTA, I.; FONTANA, F.; SIMION, M. Clinical outcomes of vertical bone augmentation to enable dental implant placement: a systematic review. **Journal of Clinical Periodontology**, [s. l.], v. 35, n. 8 Suppl, p. 203–215, 2008.

SONMEZ, N. *et al.* Evaluation of five CAD/CAM materials by microstructural characterization and mechanical tests: a comparative in vitro study. **BMC oral health**, [*s. l.*], v. 18, n. 1, p. 5, 2018.

VAIRA, L. A. *et al.* Implant-prosthetic rehabilitation of the atrophic posterior mandible with additively manufactured custom-made subperiosteal implants: a cohort study. **International Journal of Oral and Maxillofacial Surgery**, [*s. l.*], v. 53, n. 6, p. 533–540, 2024.

VAIRA, L. A. *et al.* Full-arch rehabilitation of severely atrophic maxilla with additively manufactured custom-made subperiosteal implants: A multicenter retrospective study. **Journal of Cranio-Maxillo-Facial Surgery: Official Publication of the European Association for Cranio-Maxillo-Facial Surgery**, [*s. l.*], p. S1010-5182(24)00198-7, 2024.

VAN DEN BORRE, C. *et al.* Patient- and clinician-reported outcomes for the additively manufactured sub-periosteal jaw implant (AMSJI) in the maxilla: a prospective multicentre one-year follow-up study. **International Journal of Oral and Maxillofacial Surgery**, [*s. l.*], v. 51, n. 2, p. 243–250, 2022.

VAN DEN BORRE, C. *et al.* Patient Satisfaction and Impact on Oral Health after Maxillary Rehabilitation Using a Personalized Additively Manufactured Subperiosteal Jaw Implant (AMSJI). **Journal of Personalized Medicine**, [*s. l.*], v. 13, n. 2, p. 297, 2023.

VAN NOORT, R. The future of dental devices is digital. **Dental Materials: Official Publication of the Academy of Dental Materials**, [s. l.], v. 28, n. 1, p. 3–12, 2012.